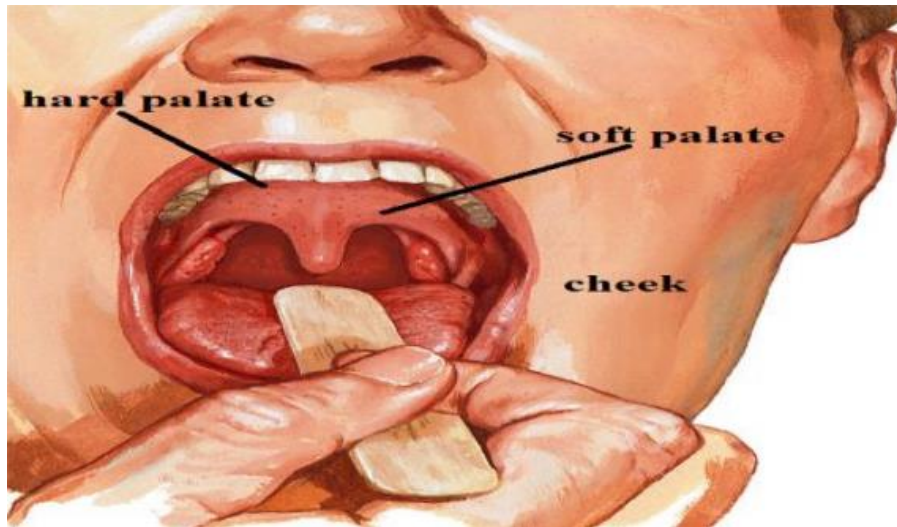
Buccopharyngeal
Fascia

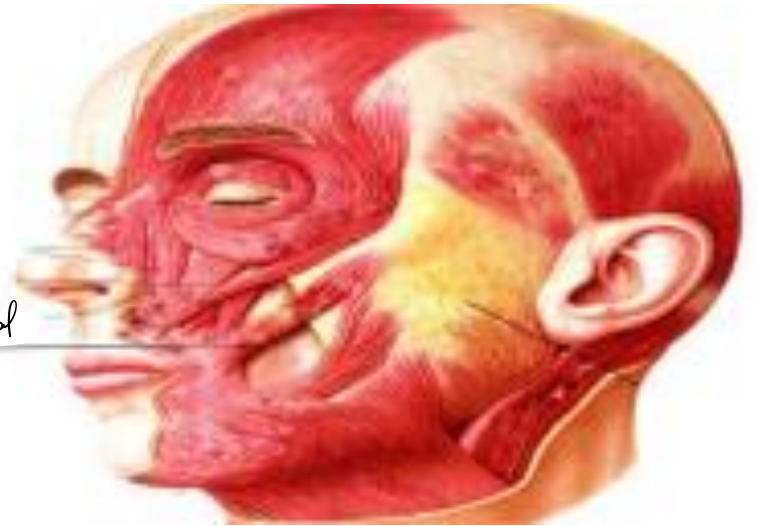

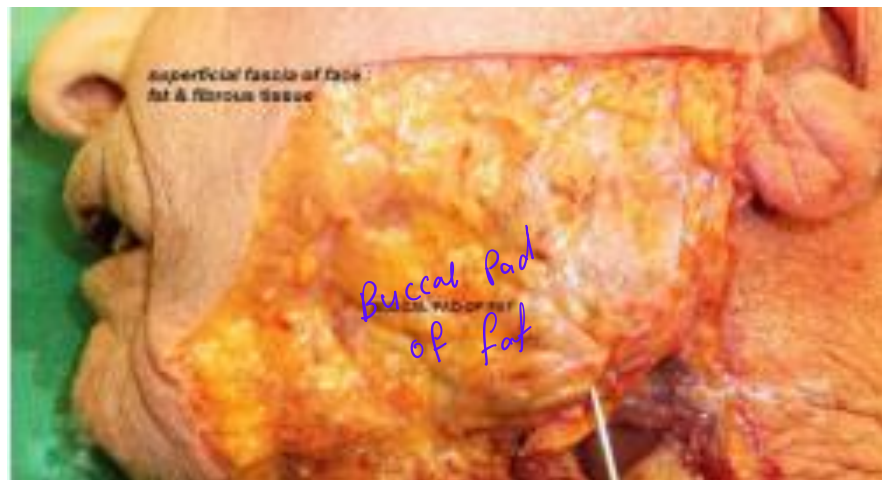

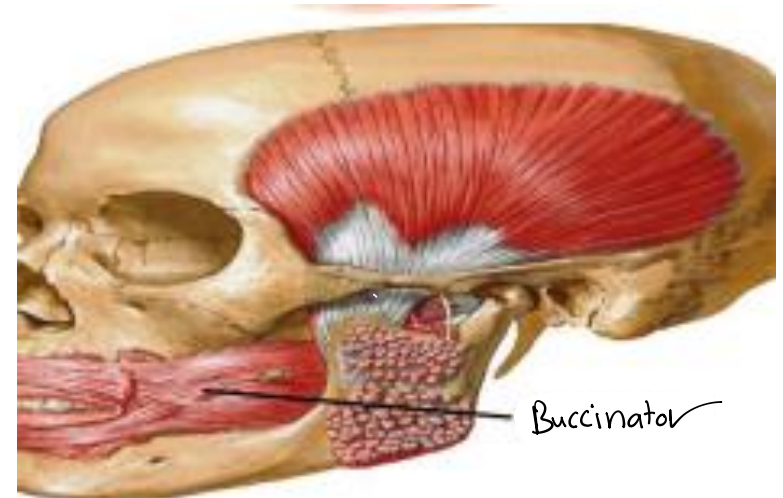

مش
مفهم

- Superficial investing cervical fascia
- Fascia of infrahyoid mm.
- Pretracheal fascia
- Buccopharyngeal fascia
- Carotid sheath
- Deep investing cervical fascia

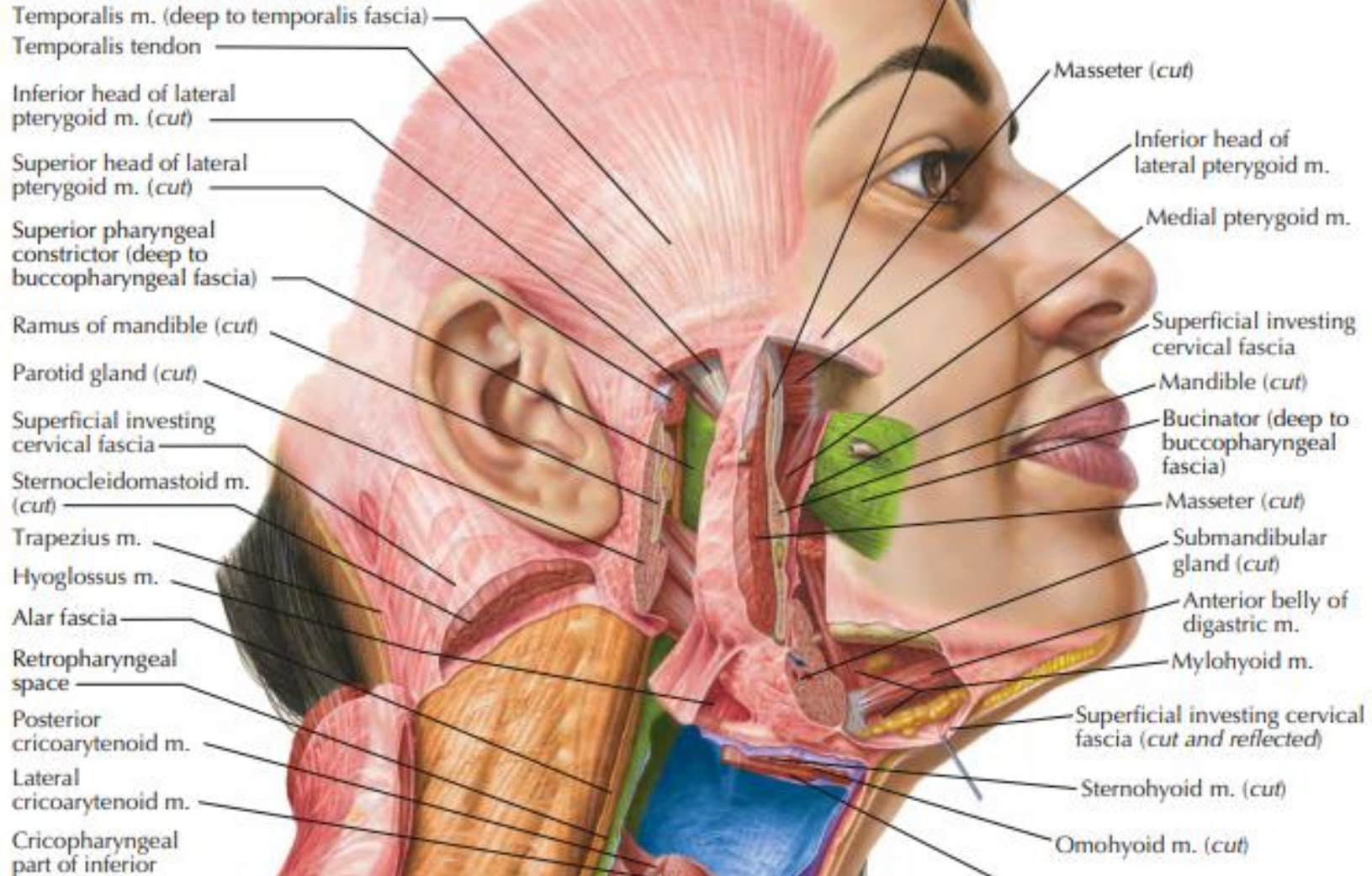

**Horizontal section
below lingula of
mandible (superior view)**



F. Netter M.D.





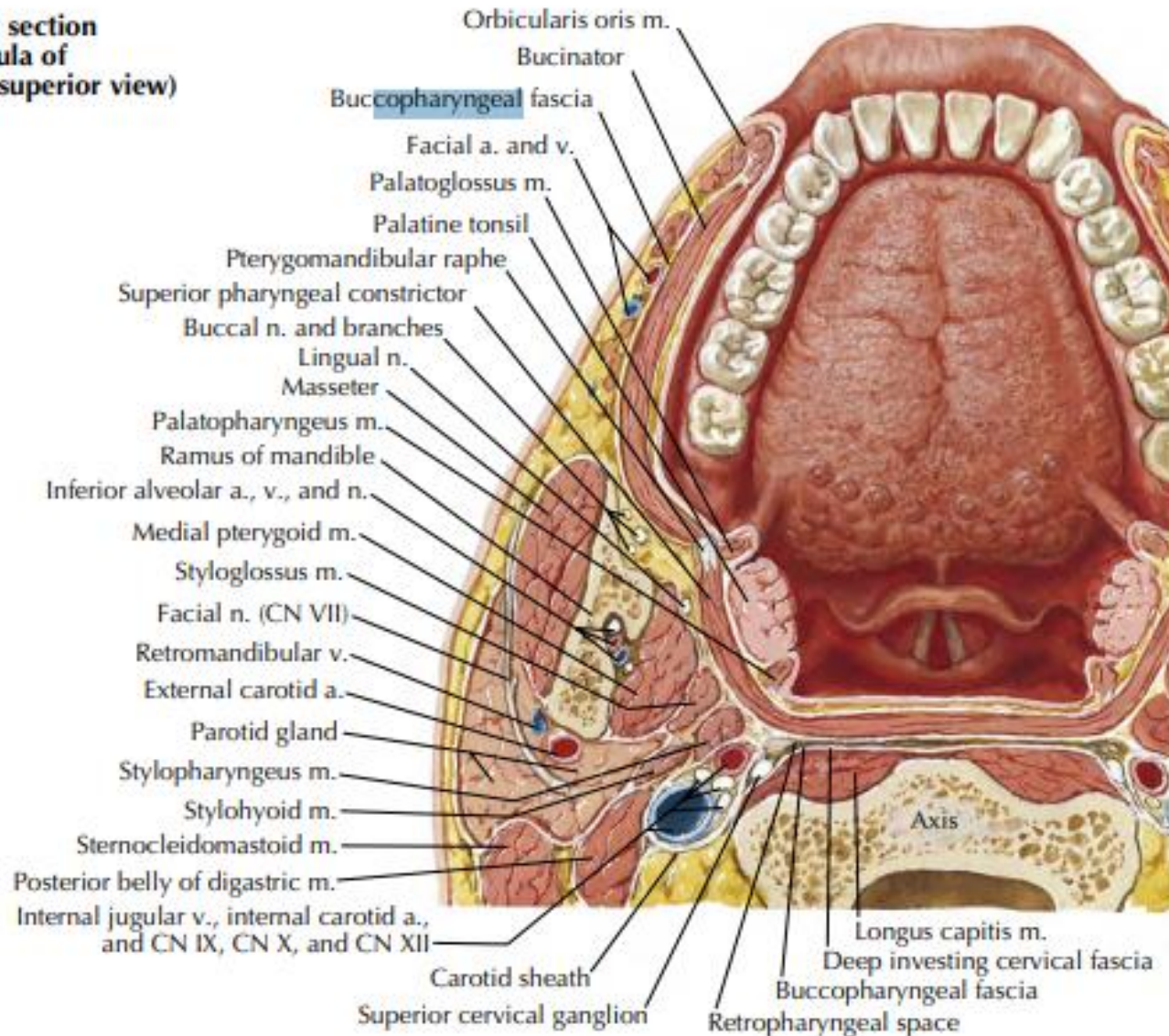

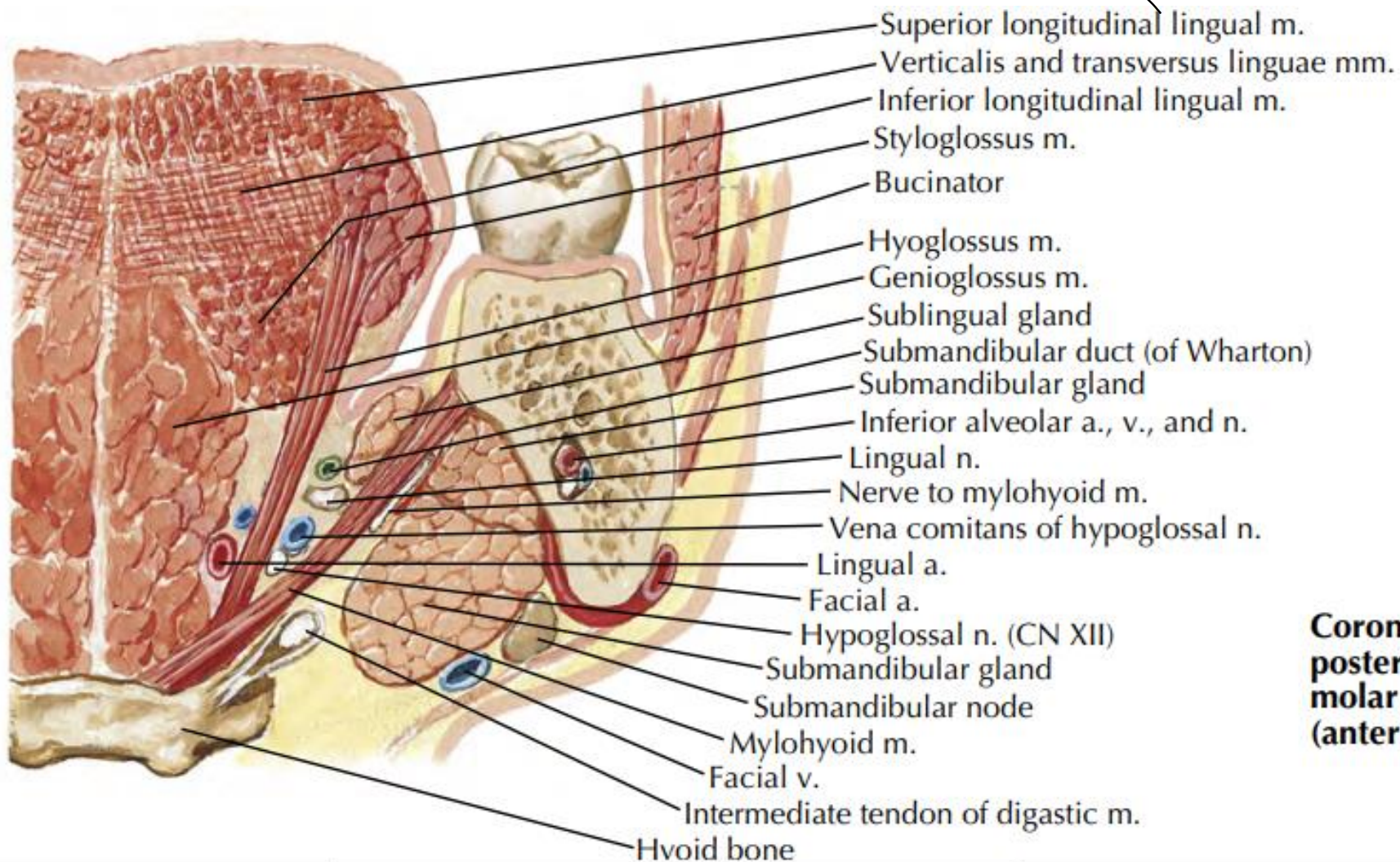

**Coronal section
posterior to 1st
molar tooth
(anterior view)**

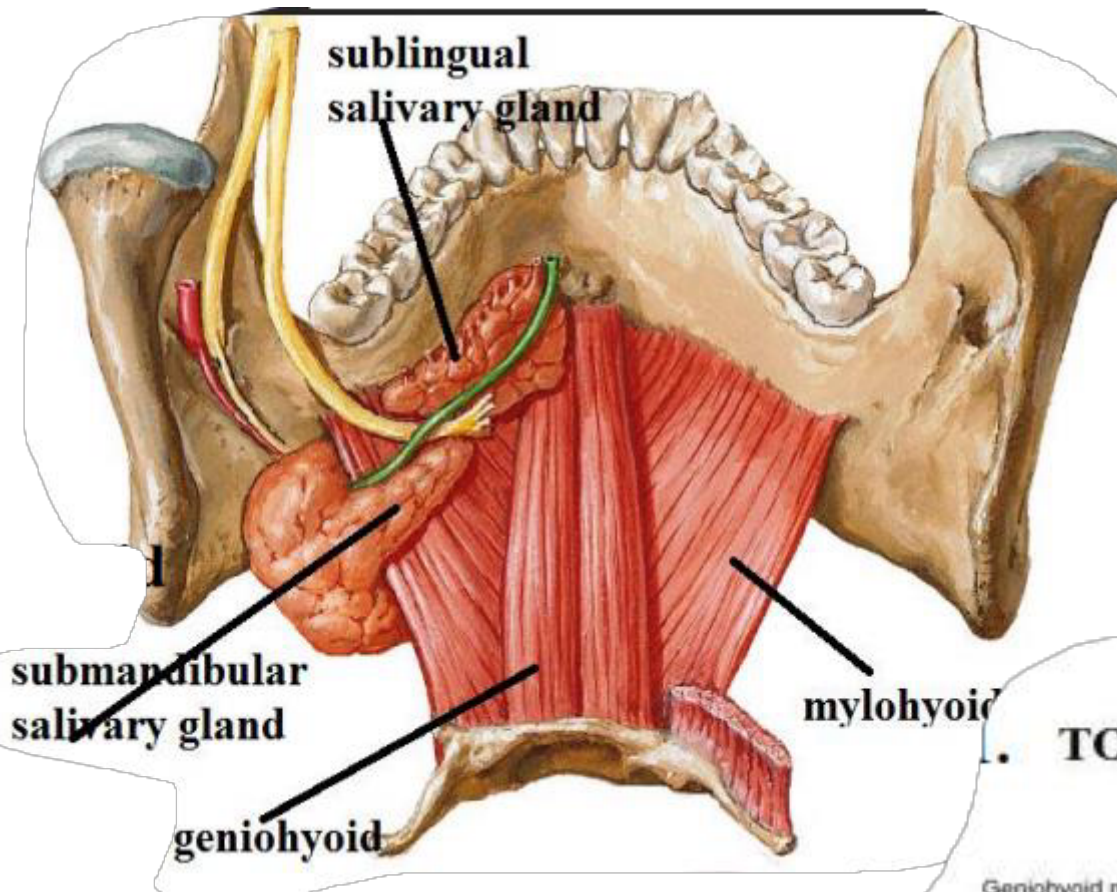

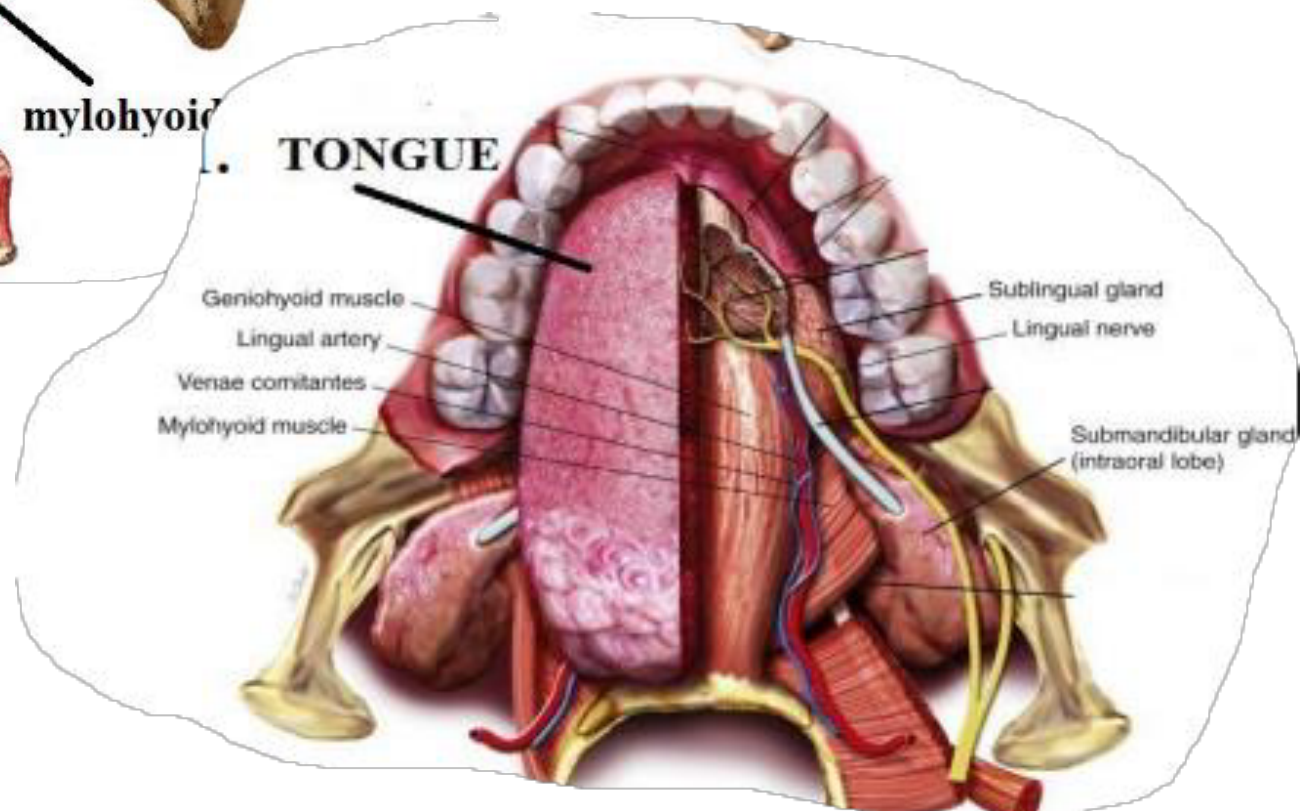

Fig 1

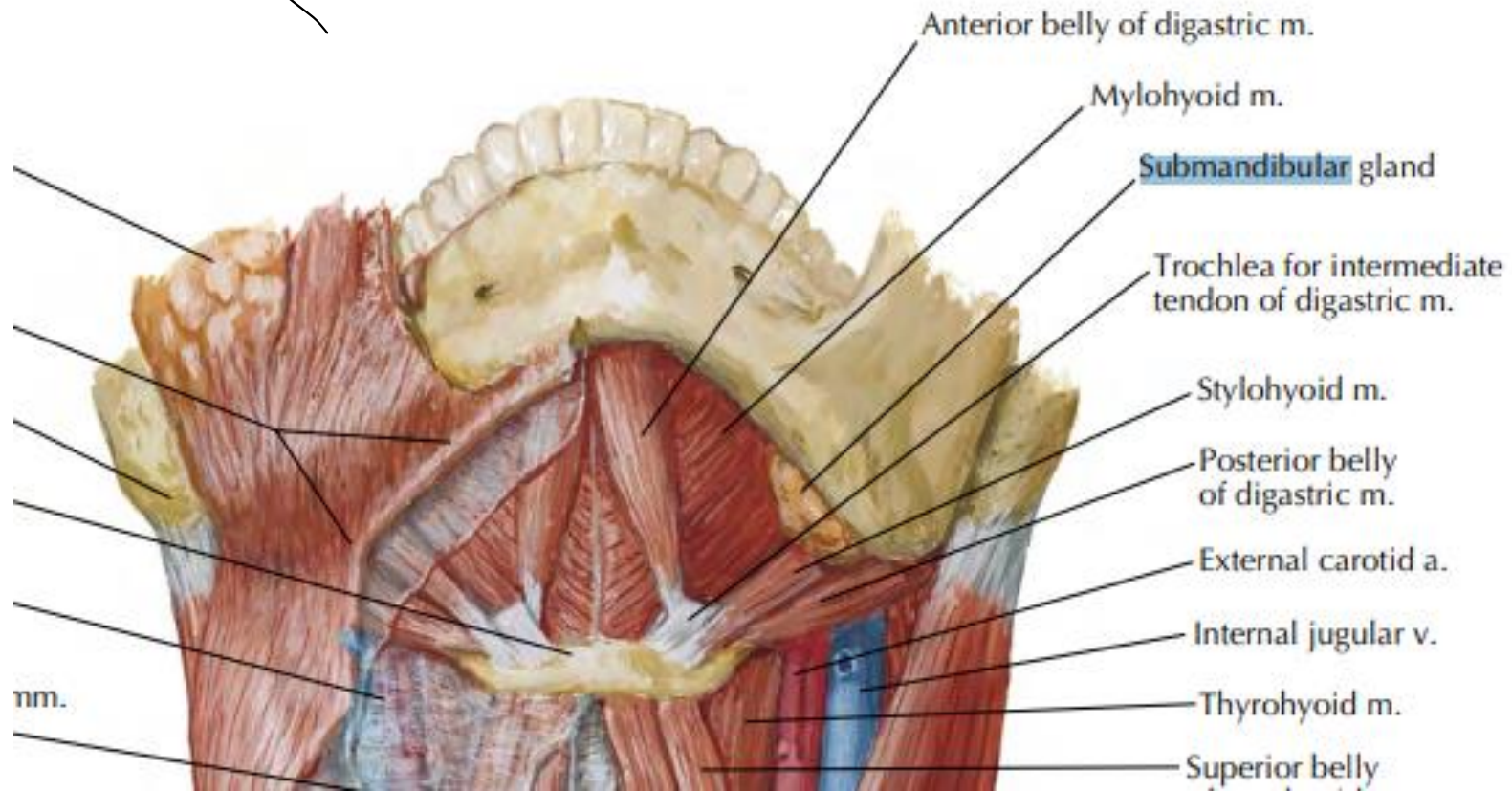

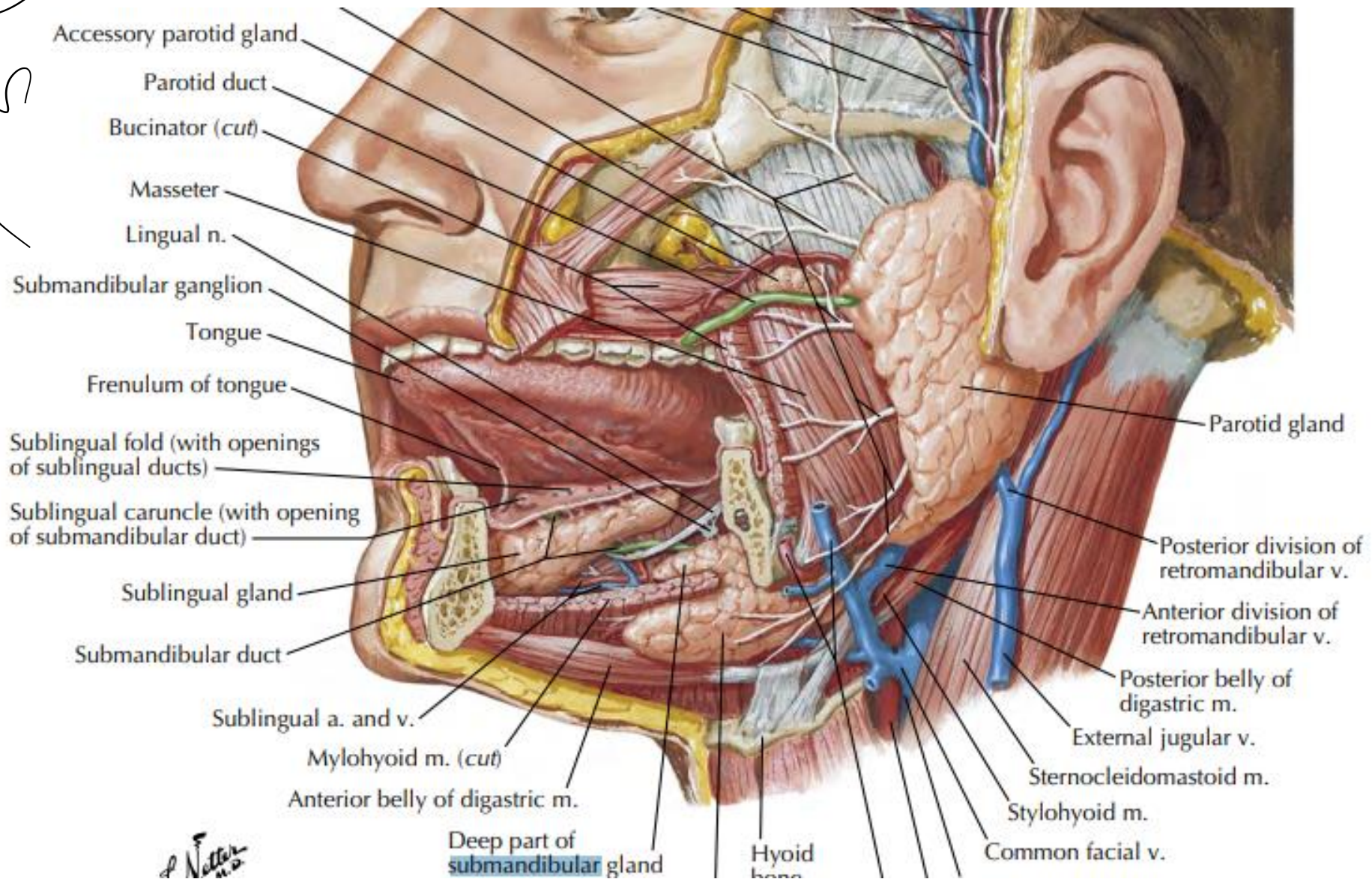

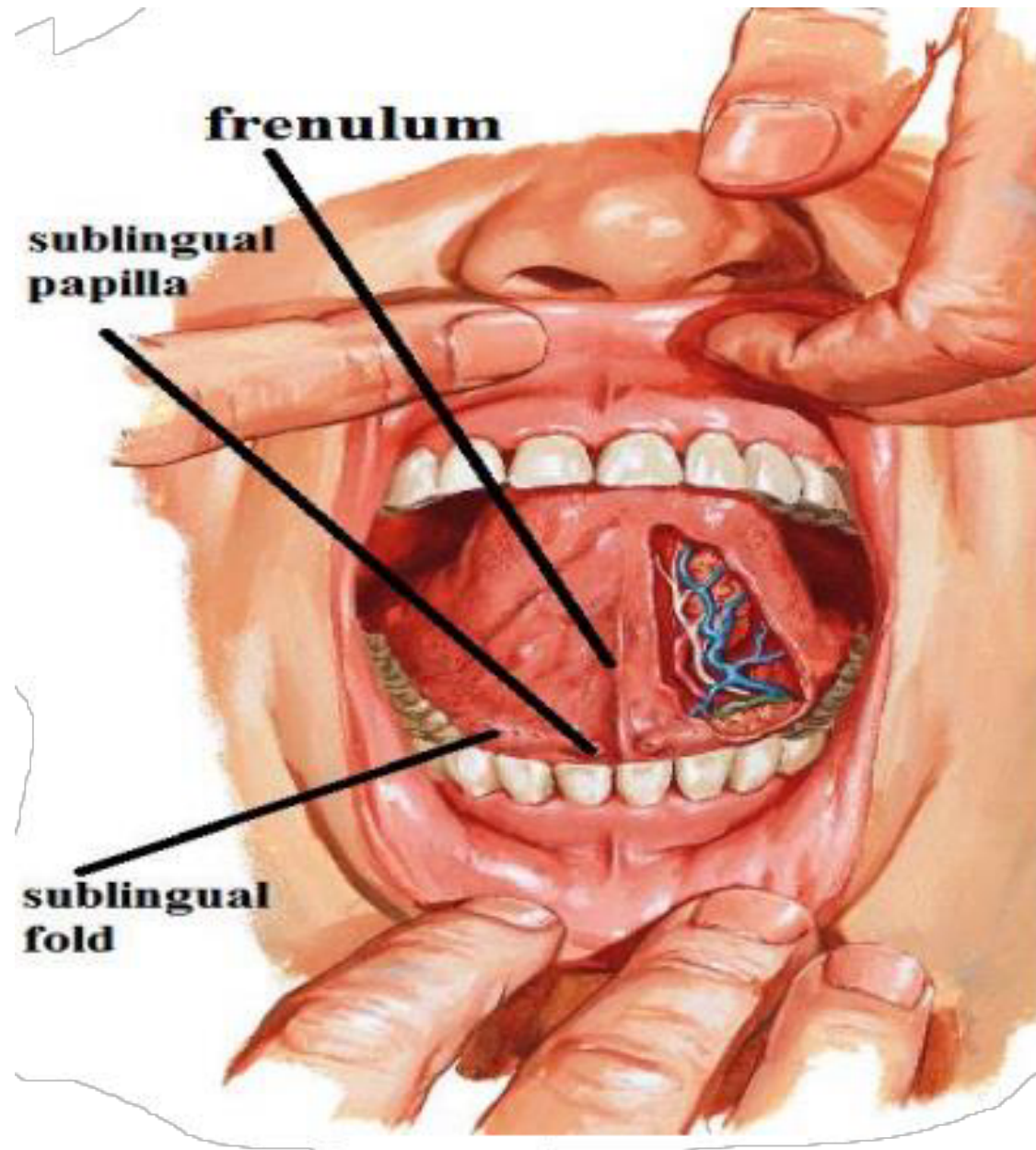

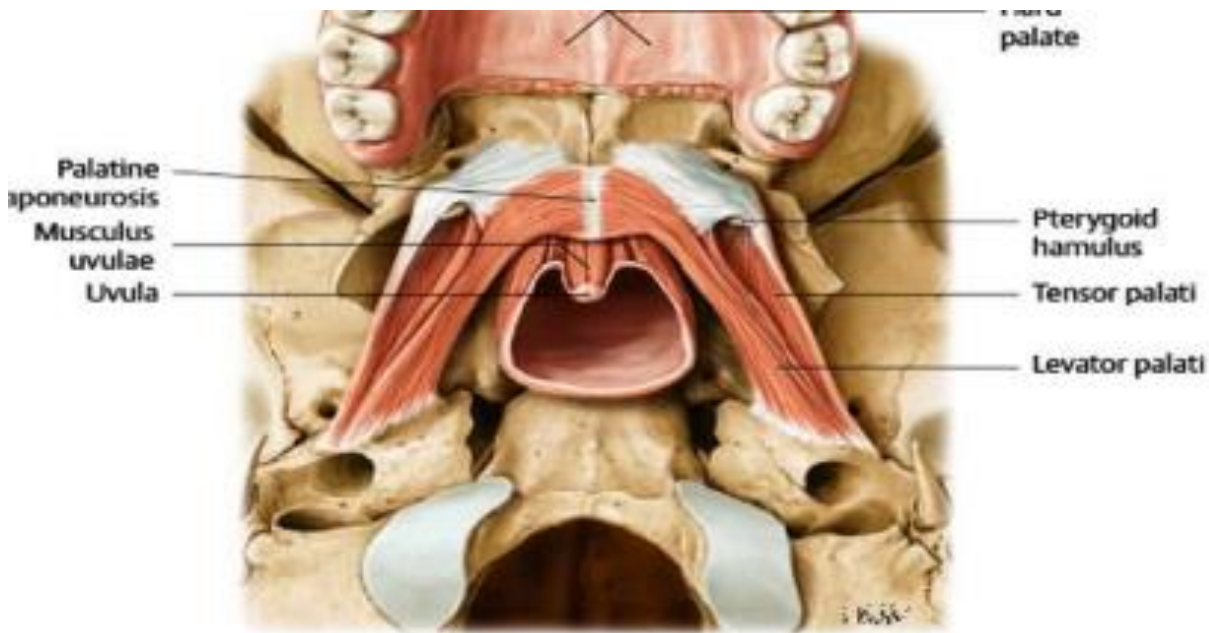

Inferior View of Hard and Soft Palate





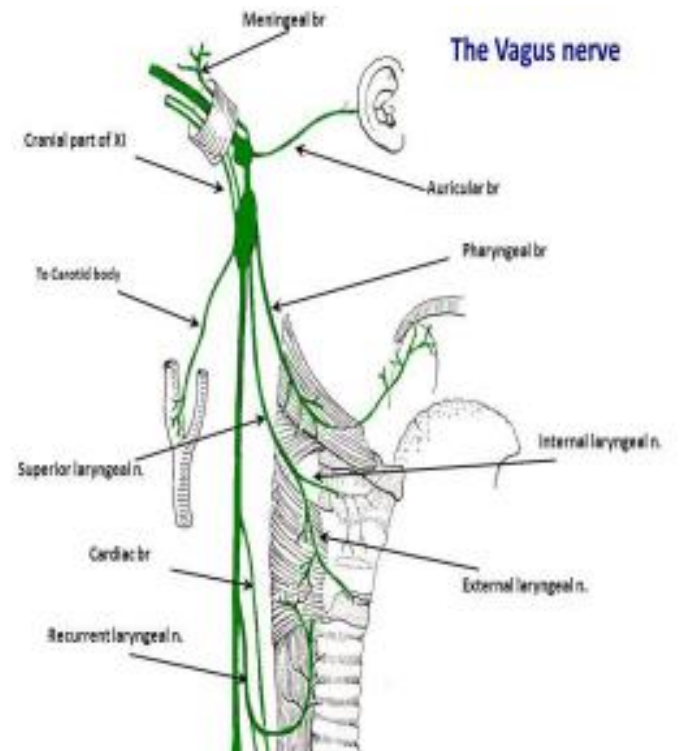

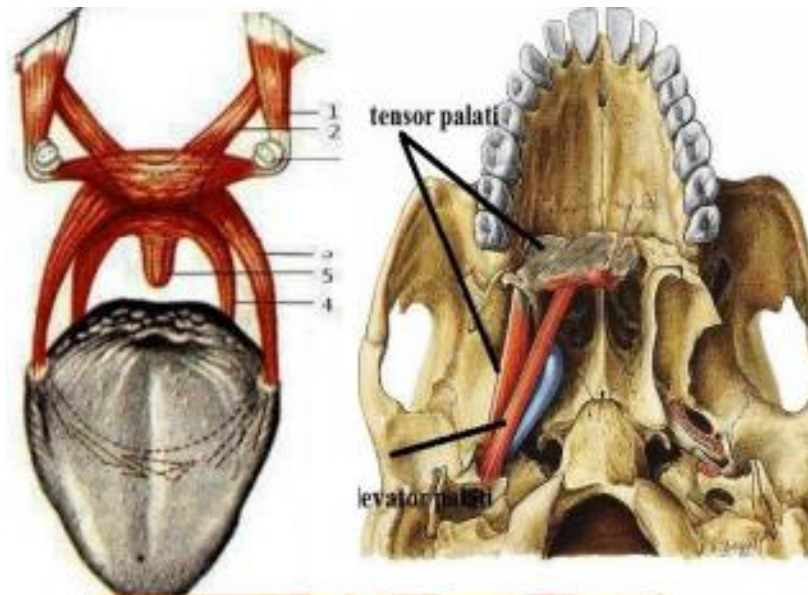

e
le

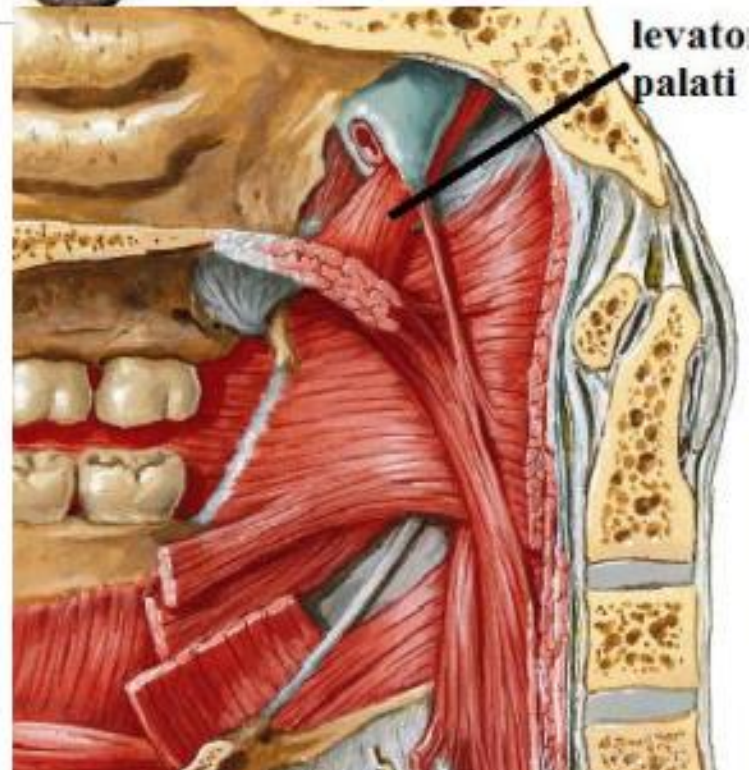

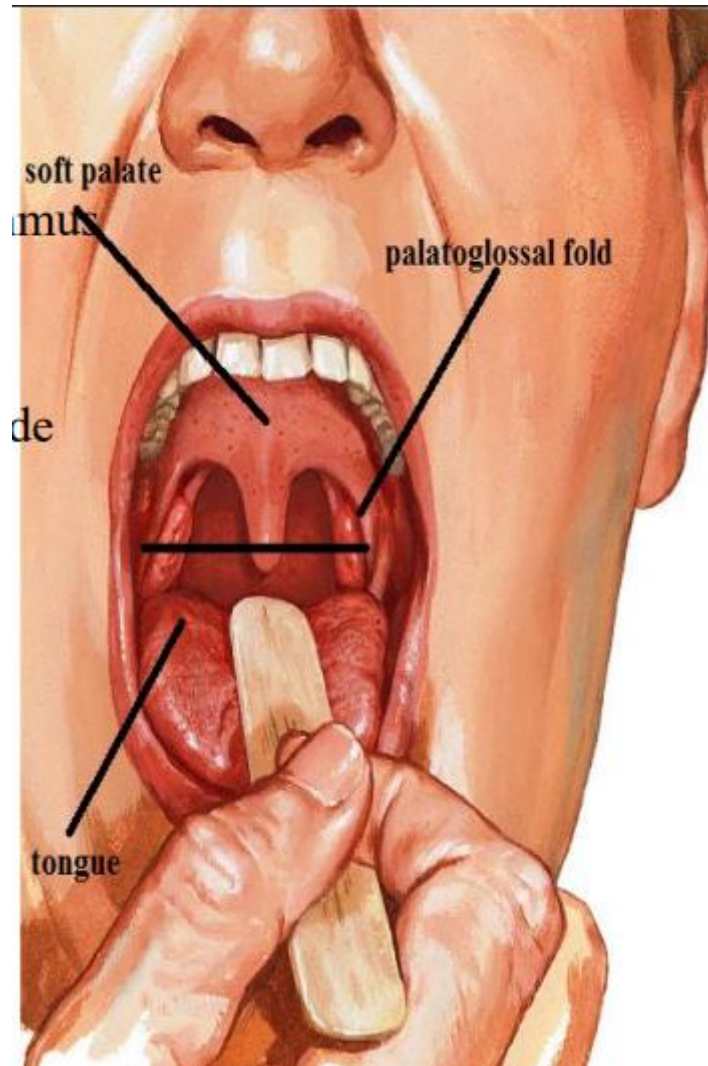

Handwritten scribbles.

Palatoglossal arch Posterior wall of oropharynx
Palatopharyngeal arch Palatine tonsil











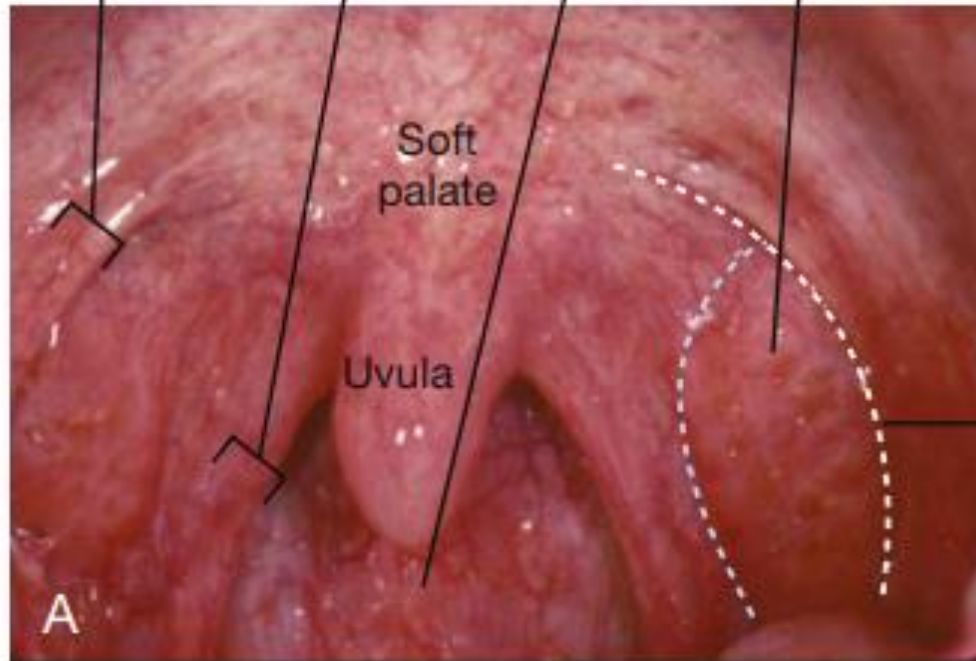

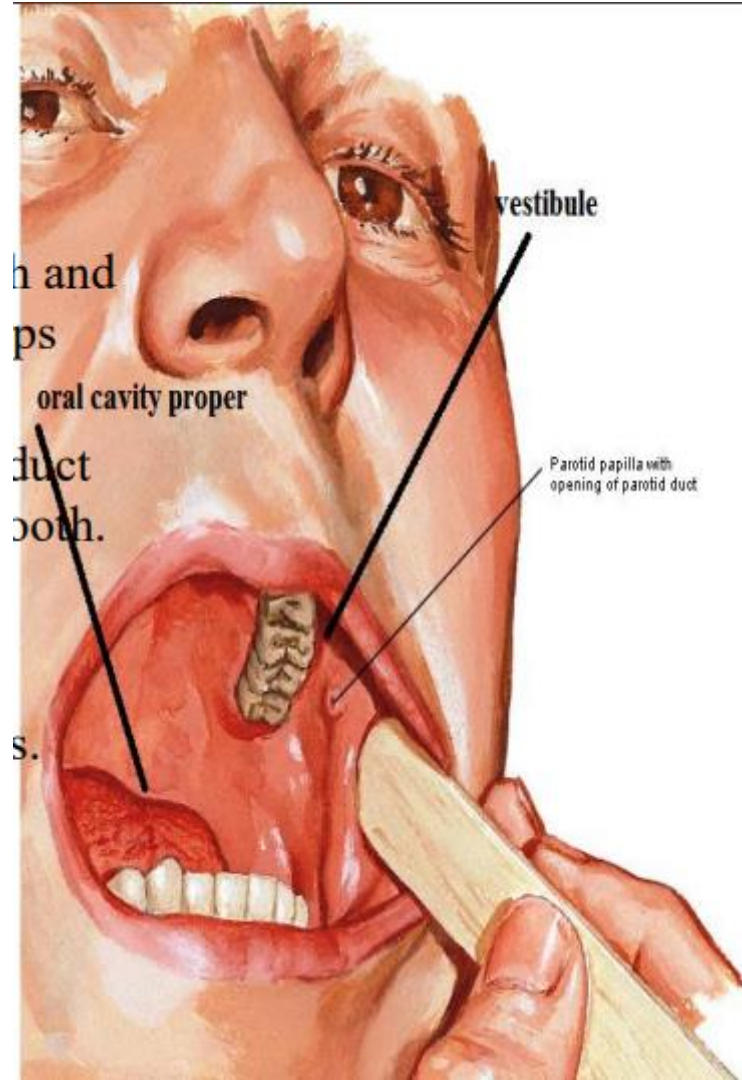

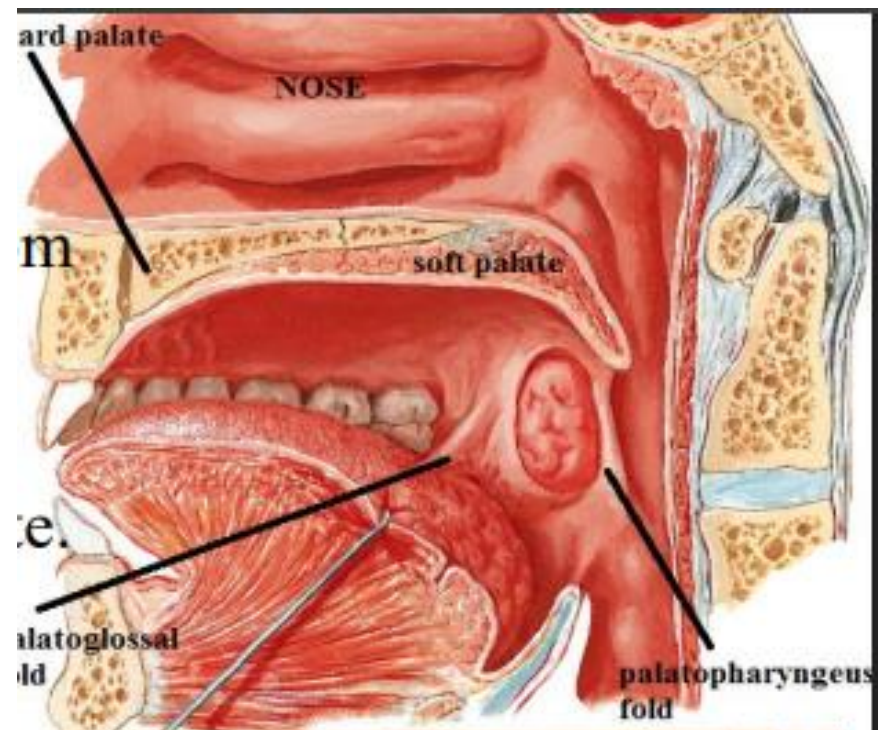

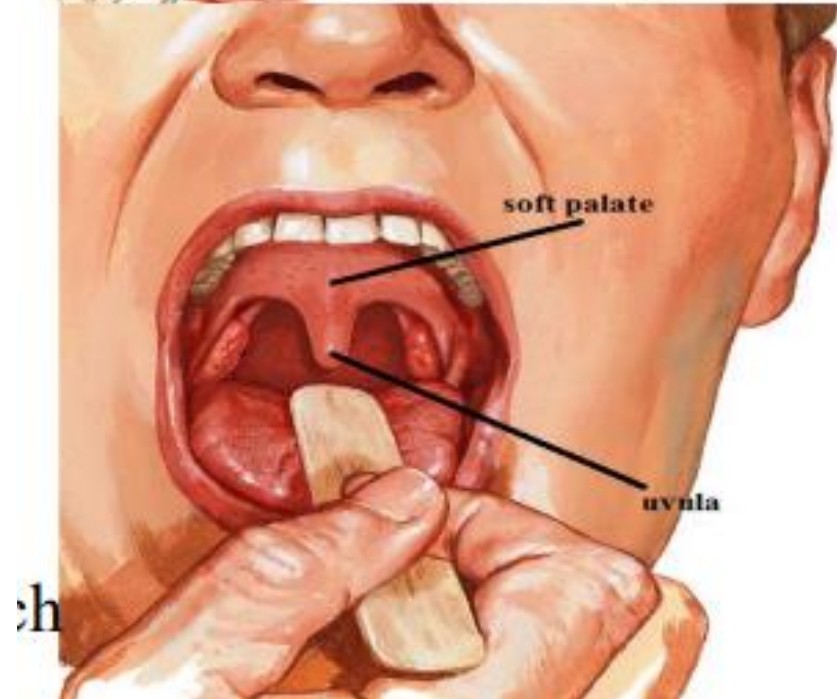

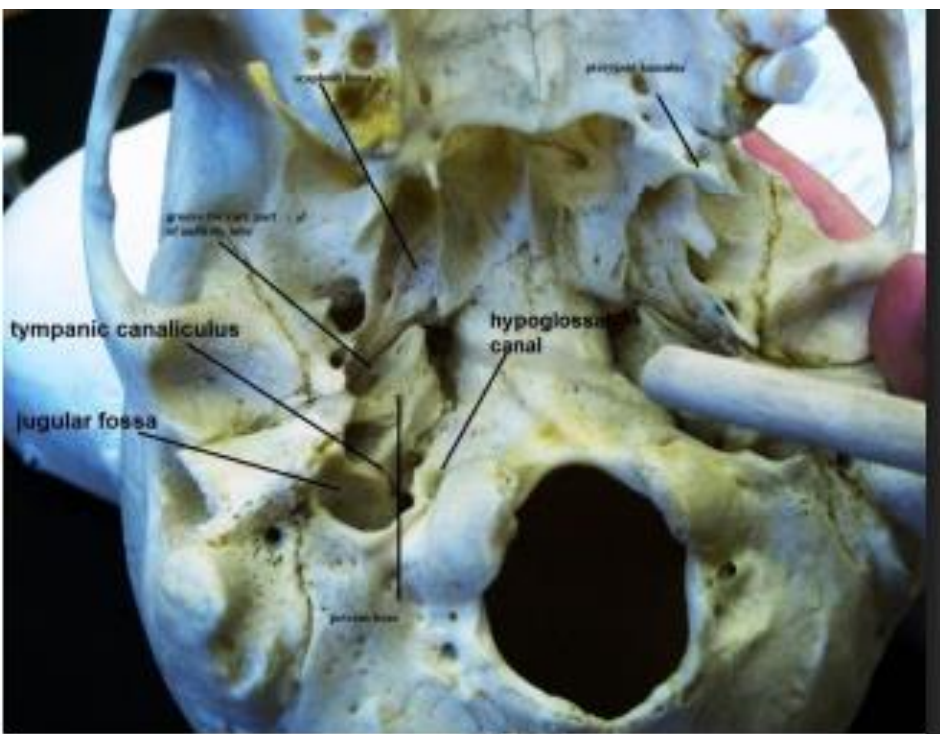

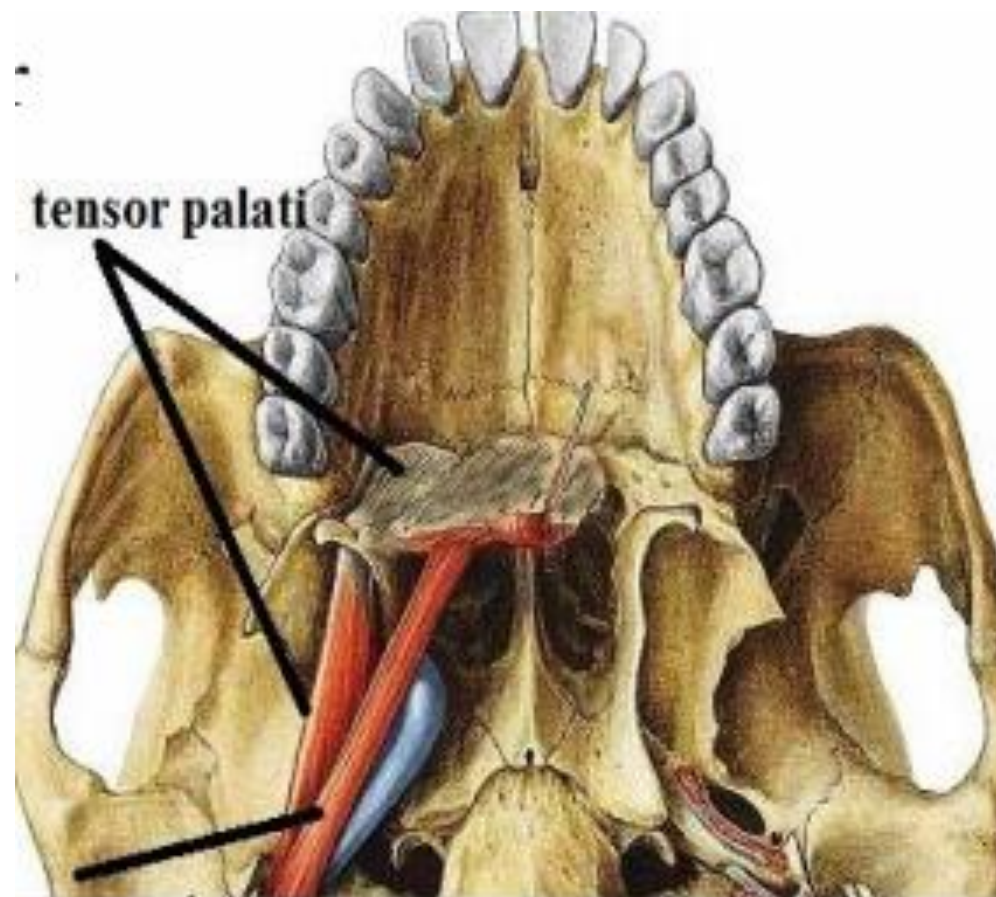

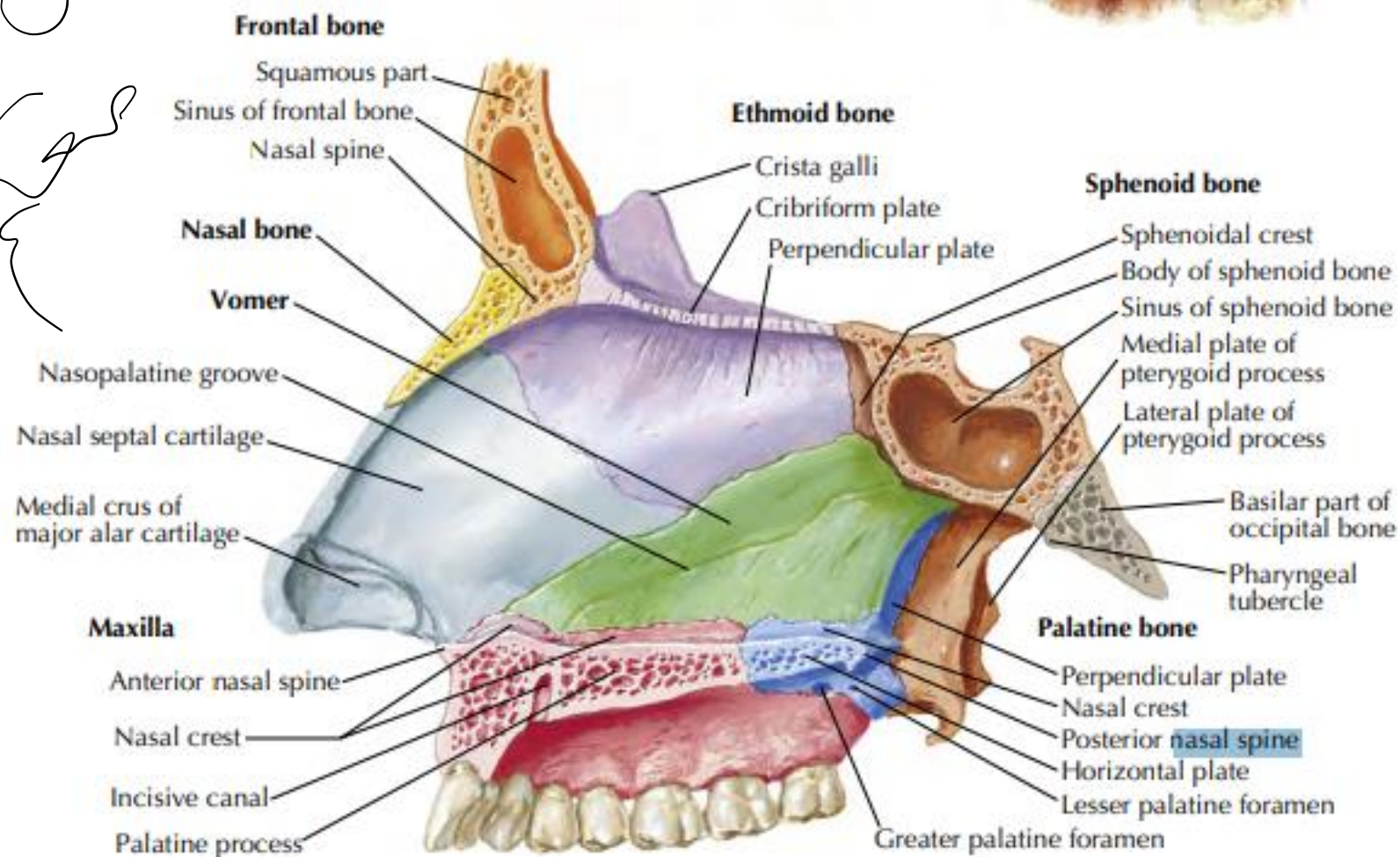

PALATE

Nerve supply of palate

Sensory:

Lesser palatine nerves: of pterygopalatine ganglion.

Tonsillar branch of Glossopharyngeal n.

Blood supply:

Arteries:-

greater palatine art.

Ascending palatine art.

Ascending pharyngeal art.

Veins:

-Accompanying veins end in: pterygoid and pharyngeal venous plexuses

